

Polyuria & Polydipsia in a Dog with a Perianal Mass

Julius M. Liptak, BVSc, MVetClinStud, FACVSc, DACVS, DECVS

Alta Vista Animal Hospital

Ottawa, Ontario



A 10-year-old, 11-kg castrated miniature schnauzer presented with a 4-month history of polyuria and polydipsia.

A firm mass measuring 4.1×5.7 cm was present in the right perianal region.

History

Polyuria and polydipsia were not associated with any other signs. Appetite and activity levels were normal. Clinical history was unremarkable, with no record of recent diseases, surgeries, or medications.

Examination Findings

The dog was alert, responsive, well hydrated, and in good body condition. Thoracic auscultation was normal, with no displacement or muffling of cardiac sounds. Ventral cervical masses were not palpable. Abdominal palpation was unremarkable. A firm mass measuring 4.1×5.7 cm was present in the right perianal region (Figure 1). On rectal palpation, a mass was detected in the dorsal sublumbar region.

Diagnostic Results

Hematology findings were within reference ranges. Abnormalities noted on serum biochemistry profile (Table 1) included elevated ALP, ALT, and total calcium. Ionized calcium was also elevated. The only abnormality noted on urinalysis was hyposthenuria (urine specific gravity 1.007; range, 1.015–1.045).

Fine-needle aspiration of the right perianal mass was consistent with apocrine gland anal sac adenocarcinoma (AGASAC).

Clinical staging involved 3-view thoracic radiography and abdominal ultrasonography. Evidence of intrathoracic abnormalities, including pulmonary metastasis, was absent on radiographs. Ultrasound abnormalities included an enlarged, heterogenous liver with diffuse multiple hypo-echoic foci, moderately enlarged spleen, and an irregular sublumbar lymph node measuring 3 cm in diameter (**Figure 2**). Ultrasound-guided, fine-needle aspirates of liver and spleen were collected. Cytology of liver aspirates was consistent with steroid hepatopathy (vacuolar degeneration); no abnormalities were noted on cytology of the splenic aspirates.



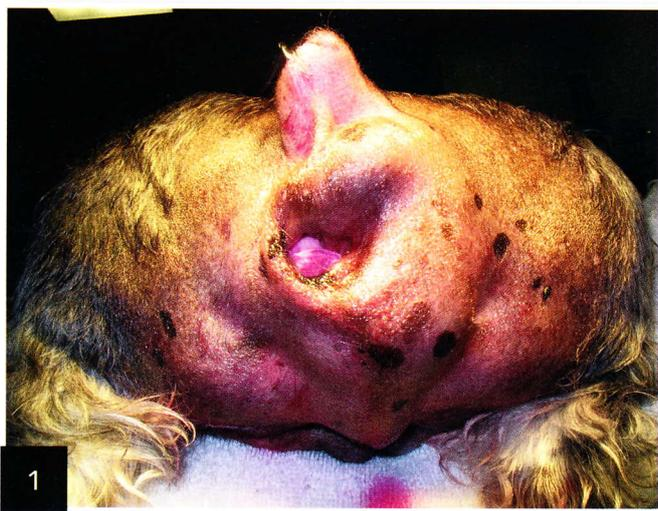

1 Right-sided anal sac mass.



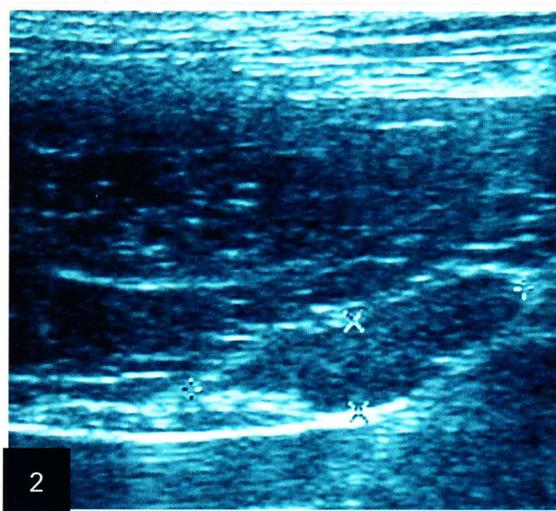

2 Abdominal ultrasound showing enlarged sublumbar lymph node.

Table 1 Abnormal Laboratory Results

Test	Result	Reference Range
Serum Biochemistry Profile		
ALP (IU/L)	305	24–141
ALP (IU/L)	157	5–95
Total calcium (mmol/L)	3.94	2.2–3
Ionized calcium (mmol/L)	1.84	1.12–1.4
Urinalysis		
Urine specific gravity	1.007	1.015–1.045

Ask Yourself



1. What are the differentials for hypercalcemia in dogs?
2. What diagnostic measures should be completed to differentiate the various causes of hypercalcemia?
3. What are the treatment options for dogs with AGASAC?
4. What is the prognosis for dogs with AGASAC?

MORE ►

AGASAC = apocrine gland anal sac adenocarcinoma

Diagnosis

AGASAC with hypercalcemia and sublumber lymph node metastasis

Preliminary Diagnosis

The combination of anal sac mass, enlarged sublumber lymph node, and hypercalcemia is highly suggestive of unilateral AGASAC with paraneoplastic hypercalcemia and suspected sublumber lymph node metastasis. Hypercalcemia is reported in 90% of dogs with AGASAC,^{1,2} because of production of parathyroid hormone-related protein (PTH-rP) by neoplastic cells.

Sublumber lymph node metastasis is reported in 47% to 72% of dogs with AGASAC.¹⁻⁴ Removal of the sublumber lymph nodes is recommended in these dogs because this can significantly improve survival time. For dogs with hypercalcemia, the metastatic lymph node, in addition to primary mass excision, also produces PTH-rP; hence excision of these nodes removes the neoplastic cells and helps resolve the hypercalcemia.

Treatment

In dogs with marked hypercalcemia, saline diuresis will be indicated. Removal of the affected anal sac may resolve mild-to-moderate hypercalcemia when secondary to AGASAC. Sublumber lymph node excision through exploratory ventral midline celiotomy, followed by unilateral closed anal sacculotomy, was performed. The owners declined adjunctive therapy.

Sublumber lymph node excision can be challenging because of poor visibility and regional anatomic structures. Sublumber lymph nodes are usually located between the terminal branches of the aorta and caudal vena cava; thus, careful dissection of the lymph node is required to avoid disrupting these vessels. The lymph nodes can also extend into the pelvic canal dorsal to the urinary bladder. Dissection is still possible in these cases, but visibility and access can be difficult. In this dog, a 3.5 × 5.5-cm sublumber lymph node was excised from between the left external iliac artery and vein dorsal to the urinary bladder (Figure 3), and a liver biopsy specimen was collected.

Closed sacculotomy was selected (Figure 4), as an open approach is not recommended because it can result in tumor seeding of the perianal space and increase the risk for local tumor recurrence.

AGASAC = apocrine gland anal sac adenocarcinoma, MST = median survival time, PTH-rP = parathyroid hormone-related protein



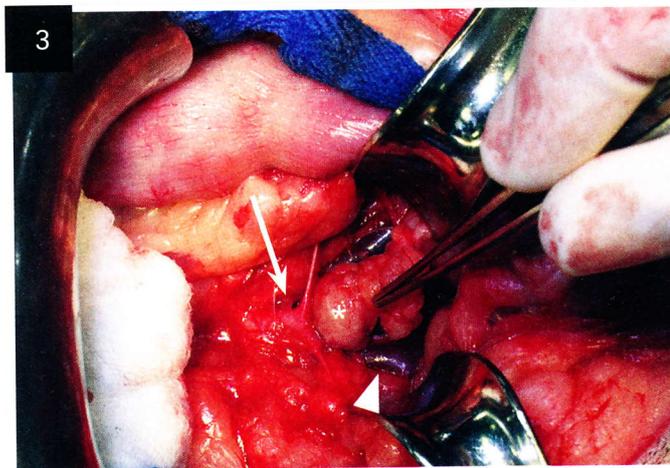

A metastatic sublumber lymph node (asterisk) extirpated from between the terminal branches of the aorta (arrowhead) and caudal vena cava (arrow).



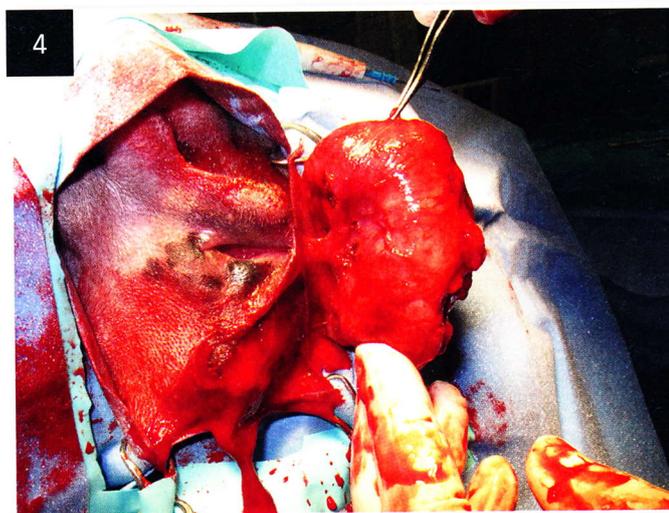

Closed anal sacculotomy for excision of the AGASAC.

Outcome

Hypercalcemia resolved the day after surgery (ionized calcium, 1.38 mmol/L). There were no surgical complications (eg, infection, tenesmus, fecal incontinence). The dog underwent physical examination, rectal palpation, and measurement of ionized calcium monthly for 3 months; testing, abdominal ultrasonography, and three-view thoracic radiography were performed q3mo thereafter. The dog was disease free and normocalcemic 10 months postsurgery. ■ cb

See Aids & Resources, back page, for references & suggested reading.



Did You Answer?

1. Differentials include:

- Primary hyperparathyroidism from parathyroid hyperplasia, adenoma, or carcinoma (rare)
- Hypercalcemia associated with malignancy (eg, lymphoma, AGASAC, carcinoma, primary and metastatic bone tumors)
- Hypoadrenocorticism
- Vitamin D toxicity (eg, excessive dietary supplementation, ingestion of cholecalciferol-containing rodenticides or plants)
- Chronic renal failure
- Miscellaneous causes include osteolytic bone lesions, vitamin A toxicosis, ingestion of calcium carbonate, and spurious increases associated with hyperalbuminemia.

2. Diagnostic measures to differentiate causes of hypercalcemia include:

- Palpation for parathyroid masses and thoracic auscultation for displaced and/or muffled cardiac sounds secondary to mediastinal lymphoma
- Rectal palpation for AGASAC
- Thoracic radiography for the detection of a mediastinal mass
- Serum biochemistry to measure total calcium, BUN, and creatinine

- Urinalysis for chronic renal failure
- Electrolyte measurement for ionized calcium, sodium, and potassium to detect hypoadrenocorticism
- If no masses are present on palpation or imaging, ionized calcium, intact parathyroid hormone, PTH-rP, and 25-hydroxyvitamin D levels should be evaluated (Table 2).

3. Treatment options include surgery, chemotherapy, and radiation therapy.

Surgery is recommended for excision of the anal sac tumor and metastatic sublumbar lymph nodes (if present). Prognosis is significantly worse without surgery. Chemotherapy options include carboplatin, tyrosine kinase inhibitors (eg, toceranib),⁶ and metronomic chemotherapy protocols. The median survival time (MST) for surgery alone and for surgery plus adjuvant chemotherapy does not significantly differ.² Radiation therapy is associated with a numerically, not statistically, superior survival time compared with surgery alone.²

4. The prognosis for dogs with AGASAC can be good.

MST was 544 days for treated dogs in a previous study (Tables 3 and 4).² Presence of sublumbar lymph node metastasis is not a poor prognostic factor if the metastatic lymph node is excised.

Table 2 Differentiating Certain Causes of Hypercalcemia

Differential	Ionized Calcium	Ionized PTH	PTH-rP	25-Hydroxy-vitamin D
Hypercalcemia of malignancy	High	Low	High	Normal
Hypoadrenocorticism	High	Normal-low	Normal	Normal
Primary hyperparathyroidism	High	Normal-high	Normal	Normal
Renal hyperparathyroidism	Low	High	Normal	Normal
Vitamin D toxicity	High	Low	Normal	High

Table 3 Survival Rates for AGASAC Treatment Options²

Treatment	MST (days)	1-Year Survival Rate (%)	2-Year Survival Rate (%)
Surgery alone	500	65	29
Surgery + chemotherapy	540	69	36
Radiation alone	657	79	38
Surgery + chemotherapy + radiation	742	80	56

Table 4 Prognostic Factors for AGASAC²

Patient Factor	MST (days) With	MST (days) Without
Chemotherapy alone	212	584
Hypercalcemia	256	584
Lung metastasis	219	584
Tumors ≥ 10 cm ²	292	584
No surgery	402	584